CASE REPORT Open Access

# "Phantom akathisia" in an amputated leg of a sarcoma patient: a case report



Mayumi Ishida<sup>1</sup>, Jungo Imanishi<sup>2,3\*</sup>, Yasuo Yazawa<sup>2</sup>, Yu Sunakawa<sup>4</sup>, Tomoaki Torigoe<sup>2</sup> and Hideki Onishi<sup>1</sup>

# **Abstract**

**Background:** Akathisia is a rather common extrapyramidal side effect of antipsychotic drugs and antidepressants, often resulting in severe discomfort for patients. However, due to the diversity of symptoms, it is often overlooked. We hereby report a case with akathisia that mainly appeared in an amputated leg.

Case presentations: A 60-year-old woman, who had undergone external hemipelvectomy for a recurrent soft tissue sarcoma, was referred to the Department of Psycho-Oncology due to worsening anxiety and restlessness. She was not unconscious or disoriented. Her chief complains included restlessness, an itching sensation in the area corresponding to the amputated left leg, and a feeling as if the lost left leg were raising itself. Detailed examination revealed that she had been administered 10 mg per day of oral prochlorperazine maleate for nausea induced by the oxycodone that had been prescribed to control post-operative pain. Akathisia was suspected and prochlorperazine maleate treatment was discontinued. All the symptoms were alleviated on the next day, and disappeared in 3 days. Eventually, she was diagnosed with akathisia.

**Conclusions:** This case indicates that the symptoms associated with akathisia can occur in an amputated extremity. Considering two previous reports of "phantom dyskinesia", extrapyramidal syndromes may result in unusual presentations if occurring in an amputated extremity. Not only should the use of antipsychotic drugs and antidepressants be carefully considered, but also closer observation of psychological symptoms is required after prescription of these drugs because the clinical presentation of akathisia can be various and confusing due to modifications caused by other factors as in this case.

**Keywords:** Orthopaedics/sarcoma, Psycho-oncology, Palliative care, Akathisia, Amputation

# **Background**

Psychological symptoms such as anxiety and depression are related to the quality of life (QOL) of cancer patients. As such, early detection and appropriate evaluation of as well as response to the symptoms associated with these psychologically abnormal conditions are required [1]. It is also expected that the need for improvement in QOL will continue to grow in importance as life

expectancy continues to rise, even for advanced cancer patients, thanks to the remarkable recent advances in cancer treatment.

Akathisia is an extrapyramidal side effect of antipsychotic drugs and antidepressants that occurs in nearly 20% of patients receiving such drugs, and it has been reported to be associated with severe discomfort for patients sometimes resulting in suicide [2, 3]. However, due to the diversity of symptoms, it is often overlooked [4]. Our Psycho-Oncology team have reported that akathisia is common among patients who have been diagnosed with cancer and that akathisia can occur even in patients who cannot move due to disease progression [5–8].

Full list of author information is available at the end of the article



© The Author(s). 2020 **Open Access** This article is licensed under a Creative Commons Attribution 4.0 International License, which permits use, sharing, adaptation, distribution and reproduction in any medium or format, as long as you give appropriate credit to the original author(s) and the source, provide a link to the Creative Commons licence, and indicate if changes were made. The images or other third party material in this article are included in the article's Creative Commons licence, unless indicated otherwise in a credit line to the material. If material is not included in the article's Creative Commons licence and your intended use is not permitted by statutory regulation or exceeds the permitted use, you will need to obtain permission directly from the copyright holder. To view a copy of this licence, visit http://creativecommons.org/licenses/by/4.0/. The Creative Commons Public Domain Dedication waiver (http://creativecommons.org/publicdomain/zero/1.0/) applies to the data made available in this article, unless otherwise stated in a credit line to the data.

<sup>\*</sup> Correspondence: jungo@saitama-med.ac.jp

<sup>&</sup>lt;sup>2</sup>Department of Orthopedic Oncology and Surgery, Saitama Medical University International Medical Center, Hidaka, Japan

<sup>&</sup>lt;sup>3</sup>Department of Orthopedic Surgery, Saitama Medical University Hospital, Moroyama, Japan

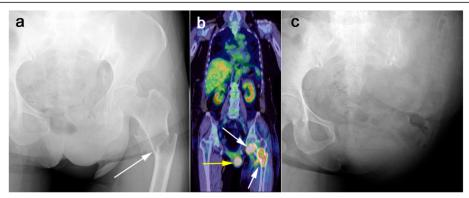

**Fig. 1 a** A radiograph showing a pathological fracture of the left proximal femur due to the second local recurrence of extra-skeletal osteosarcoma (a white arrow). **b** FDG-PET scan illustrating two abnormal uptakes (white arrows) indicating local recurrence. The bladder was shifted due to bladder herniation after the resection of the pubic bone for the first local recurrence (a yellow arrow). No other abnormal FDG uptake was detected. **c** Post-operative radiograph showing that the left leg together with the left pelvis had been amputated

Here we report a case of akathisia in a patient who had a lower limb amputated due to local recurrence of a malignant soft tissue tumour. Symptoms indicative of akathisia appeared at the site corresponding to the amputated leg but improved promptly after cessation of treatment with the causative agent.

# **Case presentation**

A 60-year-old woman with advanced soft tissue sarcoma, given oncological treatment in the Department of Orthopaedic Oncology and Surgery and the Department of Clinical-Oncology, was referred to the Department of Psycho-Oncology due to worsening anxiety and restlessness after amputation. She was initially diagnosed with Union for International Cancer Control (UICC) stage IV extraskeletal osteosarcoma in the left proximal medial thigh, with multiple lung and loco-regional lymph node metastases 4 years previously. After resection of the primary tumour and subsequent adjuvant chemotherapy, these metastases were resolved, and she then underwent careful observation. The first local recurrence occurred 18 months post-operatively, and she subsequently received second-line

chemotherapy, followed by resection of the recurrent tumour. Thirty-one months after the first surgery, she developed a second local recurrence with a pathological fracture in the left proximal femur, and underwent external hemi-pelvectomy 1 month prior to referral (Figs. 1 and 2).

After the hemi-pelvectomy, the patient suffered from post-operative pain. On the day after operation (POD 1), continuous intravenous administration of 30 mg/day of oxycodone hydrochloride was commenced. The patient began to experience nausea after the prescription of oxycodone hydrochloride, but no cause other than the opioid was apparent. The dose of oxycodone hydrochloride was reduced gradually, and 10 mg/day of oral prochlorperazine maleate was added from the sixth day postoperatively (POD 6). The nausea disappeared on POD 7, thereafter the wound pain was gradually alleviated and the oxycodone dose was reduced. On POD 32, the patient complained of an anxious feeling and malaise that suddenly appeared, asking "Why am I getting more and more anxious even though one month has already passed since surgery?" These symptoms continued to worsen, and her husband perceived that she was not

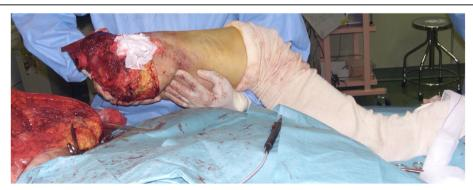

Fig. 2 Intra-operative photograph showing that the left leg had been amputated. After the amputation, the bladder was fixed to its original position and covered with a left Gluteus Maximus muscle flap

behaving as she had in the past. She complained that she felt as if her amputated left leg were raising itself, along with an indescribable sense of anxiety and restlessness.

The symptoms continued to worsen and, on POD 34, she said to medical staff "My amputated left leg does not follow my orders, rising on its own." In addition, she repeatedly shouted "Don't rise up, please stay down, please! I should not have given my consent to amputation!". She felt as if her right leg were being tickled inside, and often requested nurses and her husband to rub her right leg, which ameliorated her symptoms. She also expressed worsening restlessness, saying "I cannot stay still in anybody position. Please help me!"

The Psycho-Oncology team reviewed the aforementioned clinical course in detail and interviewed the patient and her husband on the next day (on POD 35); her physical symptoms consisted of the itching sensation in the amputated left leg, the feeling as if the amputated leg were moving itself, and the feeling of restlessness. She was not unconscious or disoriented. Furthermore, prochlorperazine maleate had been administered for 1 month. From the above, her symptoms were considered likely to be akathisia. Administration of prochlorperazine maleate was therefore discontinued.

All the aforementioned symptoms were alleviated the next day (on POD 36), and disappeared completely in 3 days. Phantom pain, which she described as "pricking", continued until death of disease 14 months after amputation, but the other symptoms never reappeared. The diagnosis of akathisia was eventually confirmed.

# **Discussion and conclusions**

We reported on an unusual presentation of akathisia in an amputated leg. In this case, after the appearance of anxiety, the patient felt an unpleasant sensation of itchiness in the amputated limb and worsening restlessness with agitation and frustration with her functional impairment. The "Diagnostic and Statistical Manual of mental disorders, 5th edition (DSM-5)" describes medication-induced acute akathisia as "subjective complaints of restlessness, often accompanied by observed excessive movements, developing within a few weeks of starting or raising the dosage of a medication or after reducing the dosage of a medication or after reducing the dosage of a medication used to treat extrapyramidal symptoms" [9]. Except for the impossibility of observing the amputated leg movement, the symptoms in this case report accorded with the aforementioned DSM-5 description, and the symptoms rapidly disappeared after discontinuation of prochlorperazine maleate administration. Therefore, we eventually diagnosed the patient with akathisia. This case indicates that the abnormalities causing akathisia occur in the central nervous system, and the symptoms can occur regardless of the presence or absence of the leg.

The symptoms in this case were characterized by the occurrence of akathisia at the site of the amputated leg. There have been no reports of akathisia in an amputated leg to date, but there have been two reports on "phantom dyskinesia", both published in the 1980s [10, 11]. Perhaps it would be appropriate to call the abnormal condition in our case "phantom akathisia", because the condition we witnessed was different from mere phantom pain or mere akathisia. In this case, phantom pain, described as "pricking" by the patient, continued until death of disease, even after all other symptoms had disappeared. Typical phantom pain is described as "shooting", "pricking", and "boring" in the past literature [12], whereas the patient in this case report described her strange feeling as "tickling", which is a common word to describe symptoms of akathisia.

Clinical presentations differ between "phantom akathisia" and mere akathisia, characterised by difficulty in the diagnosis of "phantom akathisia". In their study of 100 consecutive inpatients starting neuroleptic therapy, Sachdev and Kruk stated that the best clues to discriminate akathisia from non-akathisia were shifting weight from foot to foot or walking on the spot, inability to keep legs still, feelings of inner restlessness, and shifting of body position in the chair [13]. In 2005, Chouinard and Margolese published a manual for rating extrapyramidal symptoms in which they graded the degree of akathisia by the movement of legs and gait [14]. While the importance of evaluating leg movement in the diagnosis of akathisia was highlighted in the two publications, the movement of the "phantom leg" was unable to be observed in our case. Similar phenomena, phantom pain exaggerated or triggered by extrapyramidal symptoms, have been reported as "phantom dyskinesia" [10, 11]. Although the mechanism underlying such exaggeration or triggering of phantom pain by akathisia or dyskinesia is not yet understood, it is certain that diagnosis of extrapyramidal symptoms is difficult and probably prone to under-diagnosis or being overlooked due to its unusual clinical presentation and the invisible involuntary movement in the amputated extremity.

The diversity of akathisia symptoms often results in delayed diagnosis [4], and a delay in diagnosis can cause a severe mental burden on the patient. Indeed, in this case, the patient was overwhelmed mentally, regretting her previous decision to consent to the amputation, but later she regained peace of mind after prompt recovery from akathisia. In general, causative agents of akathisia include antiemetic drugs, such as metoclopramide and prochlorperazine maleate [15, 16], as well as first- and second-generation antipsychotics including haloperidol and chlorpromazine [17]. In a previous study on 20

cancer patients with akathisia, the onset of akathisia after the start of prochlorperazine (n = 16), haloperidol (n = 3), or chlorpromazine (n = 1) ranged from 1 to 285 days, but onset in 70% of the cases was within 1 month, as in our case [7]. It can be said that akathisia typically occurs within 1 month after the start of medication. Medical staff engaged in oncology should consider the possibility of akathisia caused by these drugs, and the medication should be discontinued if symptoms of akathisia are observed.

In conclusion, "Phantom akathisia" can be one of the diverse clinical presentations of akathisia, characterized by anxiety, restlessness, an "itching sensation" in an amputated leg, or a feeling as if the amputated leg were moving by itself. Nausea after chemotherapy, psychotic disorders, and delirium among amputees are likely situations worldwide, and causative agents for akathisia are probably used in many of these cases. By reporting our case, we would like to warn of the possibility of overlooking or under-diagnosing "phantom akathisia" due to its unusual presentation and difficulty in diagnosis.

#### **Acknowledgements**

The authors thank nurses working in B5 and B6 wards of Saitama Medical University International Medical Center for their sincere nursing for the patient, especially while she was suffering from the severe symptoms of "phantom akathisia". The authors also thank Professor Toru Akiyama from Jichi Medical University Saitama Medical Center for his heart-felt advice to the patient and her husband regarding the decision to amputate and management of the post-operative symptoms.

### Authors' contributions

IJ and YY performed surgeries and SY managed chemotherapy for the patient. IM and OH diagnosed the patient with akathisia. IM prepared the manuscript and conducted literature research. IJ added clinical information from a perspective of an oncologist, conducted additional literature research, edited the manuscript, and deepened discussion. YY, TT and OH helped to deepen discussion on the unusual presentation of this case. SY edited part of Discussion. All authors read and approved the final manuscript.

#### Funding

This work was supported by JSPS KAKENHI (Grant Number JP18K13327).

# Availability of data and materials

Not applicable.

## Ethics approval and consent to participate

Not applicable.

# Consent for publication

Written consent was obtained from the patient while she was alive.

# Competing interests

The authors declare that they have no competing interests.

#### **Author details**

<sup>1</sup>Department of Psycho-Oncology, Saitama Medical University International Medical Center, Hidaka, Japan. <sup>2</sup>Department of Orthopedic Oncology and Surgery, Saitama Medical University International Medical Center, Hidaka, Japan. <sup>3</sup>Department of Orthopedic Surgery, Saitama Medical University Hospital, Moroyama, Japan. <sup>4</sup>Department of Clinical Oncology, St. Marianna University School of Medicine, Kawasaki, Japan.

Received: 18 August 2019 Accepted: 4 March 2020 Published online: 07 March 2020

#### References

- Miovic M, Block S. Psychiatric disorders in advanced cancer. Cancer. 2007; 110:1665–76. https://doi.org/10.1002/cncr.22980.
- Shear MK, Frances A, Weiden P. Suicide associated with akathisia and depot fluphenazine treatment. J Clin Psychopharmacol. 1983;3:235–6.
- Blaisdell GD. Akathisia: a comprehensive review and treatment summary. Pharmacopsychiatry. 1994;27:139

  –46. https://doi.org/10.1055/s-2007-1014/94
- Hirose S. The causes of underdiagnosing akathisia. Schizophr Bull. 2003;29: 547–58.
- Onishi H, Wada M, Wada T, Ishida M, Kawanishi C, Mizuno K, Ito H, Narabayashi M, Sasaki Y. Diagnosis and treatment of akathisia in a cancer patient who cannot stand up or sit down, because of poor performance status: factors that make the diagnosis of akathisia difficult, and diagnosis clues. Palliat Support Care. 2010;8:477–80.
- Sunakawa Y, Wada M, Nishida T, Araki K, Endo H, Nagashima F, Ichikawa W, Miya T, Onishi H, Narabayashi M, Sasaki Y. A case of respiratory akathisia in a cancer patient: a case report. Palliat Support Care. 2008;6:79–81. https://doi. org/10.1017/S1478951508000114.
- Kawanishi C, Onishi H, Kato D, Kishida I, Furuno T, Wada M, Hirayasu Y. Unexpectedly high prevalence of akathisia in cancer patients. Palliat Support Care. 2007;5:351–4.
- Onishi H, Yamamoto W, Wada M, Nishida T, Sunagawa Y, Miya T, Kawanishi C, Narabayashi M, Sasaki Y. Detection and treatment of akathisia in advanced cancer patients during adjuvant analgesic therapy with tricyclic antidepressants: case reports and review of the literature. Palliat Support Care. 2007;5:411–4.
- American Psychiatric Association. Diagnostic and statistical manual of mental disorders 5th edidion. Washington DC: American Psychiatric Publishing; 2013.
- Jankovic J, Glass JP. Metoclopramide-induced phantom dyskinesia. Neurology. 1985;35:432–5. https://doi.org/10.1212/wnl.35.3.432.
- McCalley-Whitters M, Nasrallah HA. Tardive dyskinesia in a phantom limb. Br J Psychiatry. 1983;142:206–7.
- 12. Nikolajsen L, Staehelin JT. Phantom limb pain. Curr Rev Pain. 2000;4:166-70.
- 13. Sachdev P, Kruk J. Clinical characteristics and predisposing factors in acute drug-induced akathisia. Arch Gen Psychiatry. 1994;51:963–74.
- Chouinard G, Margolese HC. Manual for the extrapyramidal symptom rating scale (ESRS). Schizophr Res. 2005;76:247–65. https://doi.org/10.1016/j.schres. 2005.02.013.
- 15. Weiden P. Akathisia from prochlorperazine. JAMA. 1985;253:635.
- Chauhan G, Nayar P, Kashyap C. Metoclopramide-induced akathisia. J Anaesthesiol Clin Pharmacol. 2012;28:548–9. https://doi.org/10.4103/0970-9185.101967.
- Zhang JP, Gallego JA, Robinson DG, Malhotra AK, Kane JM, Correll CU. Efficacy and safety of individual second-generation vs. first-generation antipsychotics in first-episode psychosis: a systematic review and metaanalysis. Int J Neuropsychopharmacol. 2013;16:1205–18. https://doi.org/10. 1017/S1461145712001277.

#### **Publisher's Note**

Springer Nature remains neutral with regard to jurisdictional claims in published maps and institutional affiliations.

# Ready to submit your research? Choose BMC and benefit from:

- fast, convenient online submission
- thorough peer review by experienced researchers in your field
- rapid publication on acceptance
- support for research data, including large and complex data types
- gold Open Access which fosters wider collaboration and increased citations
- maximum visibility for your research: over 100M website views per year

# At BMC, research is always in progress.

Learn more biomedcentral.com/submissions

